PERSPECTIVE Acanthamoeba Keratitis: Diagnosis and Treatment Update 2009

JOHN K. G. DART, VALERIE P. J. SAW, AND SIMON KILVINGTON

• PURPOSE: To describe the current management of Acanthamoeba keratitis (AK).

• DESIGN: A perspective based on the literature and author experience.

• RESULTS: Early diagnosis and appropriate therapy are key to a good prognosis. A provisional diagnosis of AK can be made using the clinical features and confocal microscopy, although a definitive diagnosis requires culture, histology, or identification of Acanthamoeba deoxyribonucleic acid by polymerase chain reaction. Routine use of tissue diagnosis is recommended, particularly for patients unresponsive to treatment for AK. Topical biguanides are the only effective therapy for the resistant encysted form of the organism in vitro, if not always in vivo. None of the other drugs that have been used meet the requirements of consistent cysticidal activity and may have no therapeutic role. The use of topical steroids is controversial, but probably beneficial, for the management of severe corneal inflammatory complications that have not responded to topical biguanides alone. The scleritis associated with AK is rarely associated with extracorneal invasion and usually responds to systemic anti-inflammatory treatment combined with topical biguanides. Therapeutic keratoplasty retains a role for therapy of some severe complications of AK but not for initial treatment. With modern management, 90% of patients can expect to retain visual acuity of 6/12 or better and fewer than 2% become blind, although treatment may take 6 months or more.

• CONCLUSIONS: Better understanding of the pathogenesis of the extracorneal complications, the availability of polymerase chain reaction for tissue diagnosis, and effective licensed topical anti-amoebics would substantially benefit patients with AK. (Am J Ophthalmol 2009;148: 487–499. © 2009 by Elsevier Inc. All rights reserved.)

Accepted for publication Jun 1, 2009.

OST OPHTHALMOLOGISTS WILL KNOW THAT Acanthamoeba keratitis (AK) is a recently recognized infectious disease entity that is difficult to treat. There are good recent reviews of this subject.^{1,2} This perspective focuses on the diagnosis and treatment of this complex corneal infectious disease. In particular, we consider the management of diagnostic dilemmas, evidence for choice of initial therapy, and treatment of the challenging clinical problems of persistent ulceration, severe inflammation, and persistent infection, and provide guidelines for surgery.

A knowledge of some aspects of the biology of *Acanthamoebae* and of the epidemiology and pathogenesis of AK is required to understand diagnostic and treatment strategies.

BIOLOGY

ACANTHAMOEBA SPP. ARE A FAMILY OF FREE-LIVING CYSTforming protozoans that are ubiquitous in air, soil, dust, and water and can be isolated from the upper respiratory tracts of humans, 50% to 100% of whom have antibodies to Acanthamoeba.^{3,4} Acanthamoeba spp. have been classified by their cyst morphology and by using isoenzyme or mitochondrial deoxyribonucleic acid (DNA) analysis. Acanthamoeba castellanii and A. polyphaga are the most common of the 8 species reported to cause keratitis. Other genera of amoebae, Hartmannella, Naegleria, and Vahlka*mpfia*, are reportedly isolated from keratitis, although the exact role of these organisms in AK remains uncertain. Their life cycle consists of trophozoite and cyst stages (Figure, Top left and right). The trophozoite has an amoeboid shape with pseudopodia and feeds on small algae, bacteria, and other protozoans. In the cornea, they are thought to feed on keratocytes. Reproduction is asexual by binary fission. The cyst is the dormant form of the organism. Trophozoites and cysts vary in size from 25 to 50 μ m and 15 to 30 μ m respectively, which is well within the 2-µm resolution of modern in vivo confocal microscopes. Trophozoite encystment allows the organism to survive an adverse environment, including the nutrient deficiency and noxious chemicals that it is exposed to in keratitis, and is the form of the organism responsible for persistent

AJO.com

From the Corneal and External Disease Service, Moorfields Eye Hospital NHS Foundation Trust, London, United Kingdom (J.K.G.D., V.P.J.S.); Department of Pathology, Institute of Ophthalmology, University College London, London, United Kingdom (J.K.G.D.); Department of Infection, Immunity & Inflammation, University of Leicester, Leicester, United Kingdom (S.K.); and Abbott Medical Optics, Santa Ana, California (S.K.).

Inquiries to John K. G. Dart, Moorfields Eye Hospital NHS Foundation Trust, 162 City Road, London, EC1V 2PD, United Kingdom; e-mail: j.dart@ucl.ac.uk

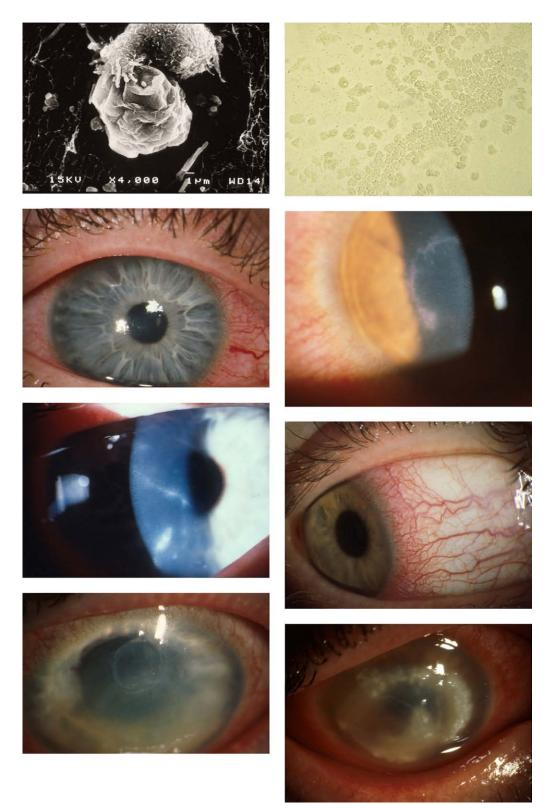

FIGURE. Acanthamoeba keratitis (AK). (Top row, left) Electron micrograph of an Acanthamoeba trophozoite excysting. The cyst wall is below the trophozoite which is extending its acanthapodia. (Top row, right) Acanthamoeba trophozoites migrating on non-nutrient agar overlain with E. coli. The pale areas in some trophozoites are contractile vacuoles. (Second row, left) Early AK showing an epitheliopathy and epithelial opacities. (Second row, right) Pseudodendritic epitheliopathy in early AK. (Third row, left) Perineural infiltrates in the stroma in early AK. (Third row, right) Limbitis in early AK. (Fourth row, left) Three-mm corneal biopsy site in AK, also showing a ring infiltrate. (Third row, right) Ring infiltrate and severe scleritis in advanced AK.

disease. It is widely accepted that because of this behavior, effective treatment of AK demands cysticidal drugs. $^{\rm 1-3}$

EPIDEMIOLOGY

CLINICIAN AWARENESS OF AK IS AN IMPORTANT STEP IN establishing or excluding the diagnosis. There are ten-fold variations in the reported incidence of the disease in the national populations, from as few as 0.15 per million in the United States to as high as 1.4 per million in the United Kingdom, with other countries for which figures are available, such as Sweden and New Zealand, having intermediate incidences. These differences have been shown, at least in large part, to relate to the prevalence of contact lens (CL) use, the contamination of domestic water and swimming pools by Acanthamoeba, the amoebicidal efficacy of CL care systems, regional variations in the availability of different CL care systems, the use of reusable soft CLs, and the prevalence of the use of diagnostic techniques for AK.^{5,6} Although still an uncommon cause of keratitis in India, where CL use is much less widespread, AK has been reported in 1% of culture-positive cases of microbial keratitis^{7,8} as opposed to 4% to 8% for countries where CL use is common.^{9,10}

• ACANTHAMOEBA KERATITIS IN NON-LENS USERS: Acanthamoeba keratitis in non-CLs wearers is often overlooked as a cause of keratitis and diagnosed late despite comprising 3% to 15% of AK cases in the United Kingdom and United States.^{11–13} In non-lens users AK is usually associated with trauma and exposure to contaminated water or soil, often in agricultural workers.^{7,12,14} Additional potential risk factors are the use of contaminated tank-fed water in the home,^{9,15} warmer weather,^{16,17} and poor socioeconomic conditions.¹⁴ AK has also been reported after surgical trauma including penetrating keratoplasty (PK) and radial keratotomy.³

• ACANTHAMOEBA KERATITIS IN CONTACT LENS US-ERS: In countries with a high prevalence of CL wear, 85% to 88% of AK cases occur in CL users. National incidence estimates for CL users vary widely, from 1.65 to 2.01 per million in the United States to 17.53 to 19.50 per million in the United Kingdom.¹³ In most series, AK comprises less than 5% of CL related microbial keratitis cases^{9–11} and is usually unilateral, although bilateral disease occurred in 8 of 106 cases (7.5%) in a United Kingdom national survey.¹³ There is an increased incidence of AK during the summer/early autumn that is probably related to the increased presence of *Acanthamoeba* in the environment during warmer weather^{5,9,17} or increased recreational activity in environmental waters.

Contact Lens Types. None of the epidemiologic studies have been either designed or powered to identify differ-

ences in the risks for AK associated with different lens types. However, soft lenses probably carry a higher risk for AK than daily-wear rigid lenses,¹⁷ and planned-replacement soft CLs, which require daily cleaning and overnight storage, probably carry a higher risk than daily disposable lenses, possibly for hygiene-related reasons.¹³ More recently orthokeratology lenses, which are rigid and worn overnight, have been associated with AK.¹⁸

The development of AK in CL users is much more strongly related to poor lens hygiene and contaminated water than is bacterial keratitis,^{13,15,19–21} for which the overnight wear of lenses remains the dominant risk factor.^{22,23}

PATHOGENESIS

• CORNEAL INVASION: The mechanisms of corneal invasion by Acanthamoeba and the immune response to it have been established for animal models and have been recently reviewed.^{24,25} Findings that may be relevant to the management of human infection are that corneal stromal degradation results from the release of multiple organisms and host-derived proteases. However, despite the ability of Acanthamoeba trophozoites to penetrate the Descemet membrane and the corneal endothelium, intraocular infection does not occur in animal experiments because of the elimination of trophozoites by the intense neutrophil response in the anterior chamber.²⁶ This mirrors the findings in human infection, although in humans the situation is more complex and extracorneal infection with Acanthamoeba has been reported occasionally (see the section on "The Extracorneal Complications of Acanthamoeba Keratitis").

• THE IMMUNE RESPONSE: In animals the innate immune response mediated by macrophages and neutrophils is pivotal to the resolution of experimental AK.^{27,28} Understanding this cellular response is important to our management of the disease, which involves control of inflammation without exacerbating infection. The use of topical dexamethasone (Decadron; Merck & Co, Whitehouse Station, New Jersy, USA), in the hamster model, accelerates both trophozoite excystment and proliferation. In addition, dexamethasone-treated trophozoites or cysts induced a significant cytopathic effect on corneal epithelial cells compared with untreated organisms. Topical steroids suppress the activity of neutrophils and macrophages and intramuscular injection of dexamethasone had a profound effect on the incidence, severity, and chronicity of keratitis in the Chinese hamster model of AK. The use of steroids in the management of human disease must be considered in the light of these findings and it is probably important that effective anti-amoebics be used when steroids are used in the management of AK.²⁹ The promotion of excystment using steroids, if this happens in humans, could

Causative Organisms	Most Common Isolates
Aerobic bacteria	Most commonly nontuberculous mycobacteria and Nocardia spp.
Anaerobic bacteria	Most commonly <i>Capnocytophaga</i> spp., <i>Propionibacterium acnes</i> , and <i>Clostridium</i> spp.
Fungi Herpes simplex virus	Yeasts and filamentous fungi
Protozoa	Most commonly <i>Acanthamoeba</i> spp. and <i>Microsporidia</i> spp.

 TABLE 1. Commoner Causes of Persistent Microbial Keratitis

be potentially beneficial by increasing susceptiblity to anti-amoebic therapy.

The role of the cell-mediated immune response has been less studied in the animal models of disease. Cell-mediated immunity is of relatively little importance in the response to infection in the Chinese hamster model and does not develop³⁰ unless a population of resident antigen-presenting cells is induced, although, when these are present, AK is prevented.³¹ Chronic or recurrent corneal and scleral inflammation in affected humans is common.³² Necrotic organisms and amoebic cyst walls have been shown to elicit an adaptive immune response in the animal model of keratitis³³ and, in humans, can remain for years in corneal tissue, where they may cause persistent corneal and scleral inflammation even when not apparently viable.³² Two severe inflammatory complications of AK in human disease, scleritis³⁴ and severe ischemic posterior segment inflammation,³⁵ have not been described in animal models. The role of corneal antigen-presenting cells may be much more important in human than in animal disease; it has been proposed that corneal antigen-presenting cells in human AK may result in a T-cell response that results in an inflammatory response in vascularized ocular tissues or that AK might induce autoimmunity through molecular mimicry.³⁵ A better understanding of the pathogenesis of these conditions is needed.

DIAGNOSIS

EARLY DIAGNOSIS AND PROMPT DELIVERY OF APPROPRIATE medical therapy is essential to secure a good prognosis. If effective therapy is delayed for 3 weeks or more the prognosis deteriorates.^{36–38} AK should be considered in any case of corneal trauma complicated by exposure to soil or contaminated water, and in all CLs wearers. This is particularly the case when the onset is slow, and the features are atypical for bacterial or fungal keratitis. In addition, the disease must be considered when there is a failure to respond to first-line therapy for bacterial or herpes simplex virus (HSV) keratitis, even when there has

TABLE 2. Comparison of Clinical Features in Patients With					
Acanthamoeba Keratitis at Presentation With Early vs Late					
Diagnosis ³⁹					

Clinical Feature	Early Disease ^a (Percentage)	Late Disease ^b (Percentage)	
Punctate keratitis	46	21	
Dendritiform ulcer	14	4 75 29 96 83	
Epithelial loss	38		
Perineural infiltrate	57		
Limbitis	95		
Ring infiltrate	19		
Uveitis	5	79	

^aLess than 1 month of symptoms.

^bGreater than 2 months of symptoms.

been a positive culture for another organism, because 10% to 23% of cases of AK may be polymicrobial^{14,39,40} or co-infected with HSV.⁴¹ In the United Kingdom, Acanthamoeba is more common than fungal keratitis and, in CLs wearers, is probably more common than HSV keratitis; failure to consider Acanthamoeba as a cause of progressive keratitis is negligent. Table 1 lists the commoner causes of progressive keratitis that will fail to respond to first-line therapy for bacterial keratitis. We take corneal cultures and biopsies for this panel of organisms when investigating such cases of progressive keratitis.

• CLINICAL FEATURES: Familiarity with the clinical features of AK is a first step in diagnosis, although this may be complicated by co-infection with bacteria or HSV. However, in uncomplicated AK there is a common pattern of progression from epithelial to stromal disease. Most patients complain of photophobia, pain, and tearing, usually in one eye, although disease may be bilateral in CLs users. The pain in early AK may be severe, and disproportionate to the clinical signs, although some patients are pain free. Absence of pain does not preclude the diagnosis.^{25,40} Typically the clinical features of AK vary according to the duration of symptoms before presentation (Table 2).^{1,39} Early disease, within the first month, is characterized by an epitheliopathy (Figure, Second row, left) including a punctate keratopathy, pseudodendrites (Figure, Second row, right), epithelial or subepithelial infiltrates, and perineural infiltrates (Figure, Third row, left), with ring infiltrates in less than 20% of patients. Anterior uveitis is uncommon at this stage. Perineural infiltrates are virtually pathognomonic for AK, being present in up to 63% of cases diagnosed within 6 weeks in some centers. They are believed to occur because trophozoites cluster around nerves. A careful slit-lamp examination may be necessary to identify them, as only 1 or 2 nerves may be affected. Limbitis (Figure, Third row, right) is a common finding in both early and late disease. Later disease, after 1 month, is characterized by ring infiltrates (Figure, Fourth row), frank ulceration, and a secondary sterile anterior uveitis, sometimes with hypopyon. In some patients endothelial plaques or a disciform reaction may cause corneal edema. Perineural infiltrates are less common in late disease. Corneal sensation is usually reduced. Further evolution to severe forms of late disease, including abscess formation, hypopyon, scleritis (Figure, Fourth row, right), glaucoma, cataract, corneal melt, corneal perforation, and posterior segment inflammation, is more common in late-presenting disease. The extracorneal manifestations of AK are discussed in the next section. Bacterial superinfection of amoebic ulcers, including infectious crystalline keratopathy, is not uncommon during prolonged treatment and should be suspected if the clinical picture worsens during the course of treatment.^{3,5,5,39}

The Extracorneal Complications of Acanthamoeba Keratitis. Cataract, iris atrophy, glaucoma, and peripheral ulcerative keratitis have all been reported as complications of severe and prolonged AK^{42,43} and have been attributed to toxicity from the use of topical biguanides and/or diamidines. Cataract may develop in about 20% of cases.^{3,43} However, other potential causes of these complications include chronic inflammation, corticosteroid effects, and the effects of vascular thrombosis or possibly intraocular infection.^{35,43} Vascular thrombosis was reported in 4 of 5 enucleated eyes with chronic chorioretinal inflammation, in the absence of any histopathologic evidence of dissemination of Acanthamoeba outside the cornea. Acanthamoeba scleritis (Figure, Fourth row, right) is believed to be unrelated to direct invasion of Acanthamoeba and attributable to an inflammatory response, of uncertain etiology, triggered by the corneal infection. The potential pathogenic mechanisms for these inflammatory responses have been discussed in the summary of the pathogenesis previously. Spread of Acanthamoeba outside the cornea has been reported in only 4 cases: 1 of keratitis, uveitis, and meningoencephalitis; another of endophthalmitis in a patient with acquired immunodeficiency syndrome; a further case of retinitis following 4 corneal transplants; and 1 case of scleral invasion. Histology on at least a further 11 eves enucleated as a result of AK have shown no extracorneal spread.³⁵ However, accurate histologic diagnosis can often be difficult, and polymerase chain reaction (PCR) would aid definitive confirmation of the presence or absence of extracorneal spread.

Although a possibility, it is currently uncertain that the anterior segment ocular complications are drug induced. There are several studies reporting use of topical biguanides without any apparent ocular complications. It is more likely that they are immune phenomena unrelated to drug toxicity, particularly given the other observed immune phenomena of scleritis and posterior segment inflammatory complications. Further clarification of the cause of these complications is needed. • CONFOCAL MICROSCOPY: Confocal microscopy is the preferred diagnostic technique in some centers,^{44–46} with sensitivity and specificity exceeding 90% for individual unmasked observers. However, there are no well-designed masked studies published of its sensitivity and specificity compared with culture- or histology-positive cases. The diagnosis of AK by PCR has been shown to have a sensitivity of over 80% and specificity of 100% in one study,⁴⁷ whereas only 24 of 31 cases of AK diagnosed by confocal microscopy were confirmed by PCR in another study.⁴⁸ We are concerned that the high sensitivity and specificity values for confocal diagnosis of AK may be center related and not representative of what can be expected elsewhere, leading to either misdiagnosis as AK or a false sense of security when there are no features of AK on confocal microscopy. Although we use the technique in the initial evaluation of cases, we do not use it for making a definitive diagnosis if there has been a poor response to therapy in cases with a negative tissue diagnosis (culture, histology of biopsies/smears, or PCR).

• TISSUE DIAGNOSIS: A definitive diagnosis of AK can only be made on the basis of culture or histology, or by the identification of the presence of amoebic DNA with PCR. A positive culture is invaluable for organism identification, drug sensitivity testing, and typing for epidemiologic information. The protocols we use for specimen collection and handling, histopathology, and culture techniques are described in the Supplemental Text available at AJO.com because these techniques are often cited as being difficult and unproductive,⁴⁵ which is not the case in the United Kingdom where they are widely used, or in some centers in the United States.⁴⁶ A tissue diagnosis was obtained in 177 of 349 cases (50%) reported in two United Kingdom national surveys.^{13,17} In our own center, we have reported positive cultures in up to 58 of 101 cases (57%) and histology in 17 of 55 (31%)49 and 13 of 20 (65%) cases respectively.³⁹ Identification of Acanthamoeba by PCR, with two different pairs of primers, showed a sensitivity of 84% and a specificity of 100%; it was positive in 16 of 19 epithelial samples (84%) compared to 10 of 19 (53%) culture positive,⁴⁷ similar to results reported elsewhere.^{46,48}

As PCR is not routinely available, our protocol for tissue diagnosis includes corneal cultures and a corneal epithelial and stromal biopsy (Figure, Fourth row, left) in some cases. All diagnoses of AK are regarded as provisional unless there is a positive tissue diagnosis, and repeated efforts are made to achieve this in cases that respond poorly to treatment.

TREATMENT

WE INSTITUTE TREATMENT FOR AK, AFTER TAKING TISSUE for diagnosis as described, on the basis of clinical signs consistent with the diagnosis, particularly when perineural

Author	Year	Numbers	Treatment	Outcome	PK	Relapsing Disease
Bacon ³⁹ 1993 72 patients	25/72 (35%) PHMB	≥6/9 in 58/73 (79%)	23/72 (32%)	8/72 (11%)		
			55/72 (76%) propamidine	≤6/36 in 9/73 (12%)		
			22/72 (31%) other		Acute PK 21/72 (29%)	
Larkin ⁵⁹	1992	6 patients	PHMB 0.02%	5/6 resolved		
Ishibashi ⁷⁵	1990	3 patients	Miconazole 0.1% + oral itraconazole	\geq 6/12 in all 3 patients		
Duguid ⁴⁹	1997	105 patients	PHMB 0.02% + propamidine	≥6/12 in 88/105 (79%)	10/105 (9%)	19/105 (17%)
				≤6/36 in 18/105 (16%)		
				2/105 (2%) loss of eye		
Mathers ⁵⁵ 2006 58 patients	0.02% or 0.04% chlorhexidine alone	Apparently all successes				
		[letter to editor]	8 patients: 0.06% chlorhexidine + oral ketaconazole + topical steroids	1/8 failure		
Seal ⁷⁶	1996	12 patients	Chlorhexidine + propamidine	"all successfully treated"		
Azuara-Blanco77	1997	10 patients	PHMB 0.02% + propamidine	≥6/12 in 10/10 (100%)	2/10 (20%)	
Park ⁶⁷ 1997 36 patients	19 patients topical steroid + anti-amoebics	14/19 (73%) steroid patients	5/19 (26%) steroid patients			
	17 patients anti-amoebics alone	"cured"	4/17 (23%) nonsteroid patients			
		13/17 (76.5%) nonsteroid patients "cured"				
Kosrirukvongs ⁶⁴	1999	6 eyes	Chlorhexidine 0.006%	≥6/18 in 5/6 eyes (83%)		
Hargrave ⁷⁸ 1999 60 eyes	Propamidine + neomycin-polymyxin-gramicidin	50/60 (83%) "success"	17/60 (28%)			
				7/60 (12%) lost/enucleated		
Perez-Santonja ⁶¹	2003	—	PHMB or chlorhexidine ± hexamidine or brolene ± topical steroids			11/180 (6%)
Butler ¹⁰	2005	20 patients	PHMB + propamidine ± other	≥6/12 in 15/20 (75%)	6/20 (30%)	5/20 (25%)
	17/20 (85%) "other," ie, chlorhexidine 0.02% or Neosporin	≤6/36 in 1/20 (5%)	Acute PK 5/20 (25%)			
Sun ⁴⁰	2006	20 patients (all	Chlorhexidine 0.02% + neomycin+ metronidazole	≥20/100 in 7/20 (35%)		
unilateral)	0.4% \pm oral itraconazole	≤count fingers in 10/20 (50%)				
Thebpatiphat ⁷⁹ 2007 20 eyes	18/20 PHMB + propamidine + Neosporin	≥20/30 in 10/20 (50%)				
	2/20 PHMB + Neosporin	≤count fingers in 5/20 (25%)				
	11/20 oral itraconazole					
	11/20 topical steroids					
Lim ⁶³ 2008 51 eyes	Randomized controlled trial	24/28 (86%) "success" with	2/28 (7%) chlorhexidine			
		28 eyes chlorhexidine 0.02%	chlorhexidine	patients		
	23 eyes PHMB 0.02%	18/23 (78%) "success" with PHMB	3/23 (13%) PHMB patients			

infitrates are present, supported by confocal microscopy findings when these are available. The diagnosis is regarded as provisional until we have a positive tissue diagnosis, but we do not continue to culture a patient, or take biopsies, if the response to treatment for AK is good.

• AMOEBICIDAL AGENTS: There are currently no drugs that are licensed for use in AK in any country, and information about safety and efficacy has to be derived from published case series. Acanthamoeba trophozoites are sensitive to most available chemotherapeutic agents (antibiotics, antiseptics, antifungals, antiprotozoals including metronidazole, antivirals, and antineoplastic agents). However, persistent infection is related to the presence of Acanthamoeba cysts, against which very few of these agents have any effect,^{50,51} and only agents that are cysticidal in vitro against cysts can be expected to be effective as therapy. Although neomycin has been widely used, it is ineffective against cysts in vitro.⁵⁰ In addition, like all aminoglycosides it is toxic to the corneal epithelium and can often result in indolent corneal ulceration that may be incorrectly attributed to disease activity. We do not think that neomycin has any role in modern therapy. Cysts have also shown a high in vitro resistance against the imidazoles, 50 the newer antifungals, caspofungin 52 and voricon-azole, 53 and the antineoplastic agent miltefosine, 53 even though these agents have been used successfully in cases of systemic Acanthamoeba infection (in which the role of the cyst may be less important). The diamidines and biguanides are currently the most effective cysticidal antiamoebics in vitro and their use is supported by substantial case series. Table 3 summarizes treatments delivered in case series of AK. Metronidazole (Flagyl; Pfizer Inc, New York, New York, USA) has been used for several cases in one series⁴⁰ but has no effect in vitro.⁵⁴ For these reasons topical therapy with biguanides with or without the addition of diamidines is currently the mainstay of treatment for AK.

Biguanides. The two biguanides that are in use are polyhexamethylene biguanide (PHMB) 0.02% to 0.06% (200 to 600 μ g/ml) and chlorhexidine 0.02% to 0.2% (200 to 2000 μ g/ml) (available from Moorfields Pharmaceuticals, London, United Kingdom and other manufacturing pharmacies elsewhere). Concentrations of the biguanides over 0.02% have been used by us and others for resistant cases;⁵⁵ the 0.2% preparation of chlorhexidine has been shown to be effective in a randomized clinical trial of fungal keratitis in which development of cataract or other toxicity was not identified as a clinical problem.⁵⁶ Other biguanides such as alexidine and the amidoamine myristamidopropyl dimethylamine have also shown to have good anti-acanthamoebal efficacy in vitro and merit further investigation, but they have not yet been used clinically.^{57,58}

The biguanides interact with the cytoplasmic membrane, resulting in loss of cellular components and inhibition of respiratory enzymes.⁵⁹ In vitro studies have shown the cationic agents chlorhexidine and PHMB to have the best and most constant amoebicidal and cysticidal activity of drug classes studied to date.^{50,60} Both drugs have been effective clinically as primary therapy, as well as in cases in which medical failures have occurred with other agents^{50,59,60} (Table 3). PHMB and chlorhexidine each have minimal cysticidal concentrations (MCC) approximating 2 μ g/ml, 100 times lower than the concentration of the topical solutions in widespread use, although MCC as high as 3 µg/ml for PHMB and 12.5 µg/ml for chlorhexidine have been reported for a series of clinically resistant cases.^{58,61} Clinically, corneal epithelial toxicity has been minimal for both chlorhexidine 0.02% and PHMB 0.02%. However, chlorhexidine 0.05% has corneal toxicity in the rabbit model, whereas PHMB has been shown to be nontoxic to mammalian epithelia at a concentration of 20%.⁶² There has been no evidence of chlorhexidine toxicity in several large case series using a range of chlorhexidine concentrations.^{56,63,64} These findings support the use of biguanides as first-line treatment for AK either alone or in combination with diamidines, with which there may be a synergistic or additive effect.⁶⁰

Diamidines. Available diamidines include propamidine isethionate 0.1% (1000 μ g/ml) (Brolene; May and Baker, Dagenham, United Kingdom) and hexamidine 0.1% (1000 μ g/ml) (Desomedine; Chauvin, Montpellier, France); these are licensed as antibacterials in some European countries.

The antimicrobial effects of the diamidines result from the cationic surface-active properties inducing structural membrane changes affecting cell permeability. When these molecules penetrate into the amoebic cytoplasm, denaturation of cytoplasmic proteins and enzymes occurs. Propamidine and hexamidine have been effective clinically against both the trophozoite and cyst forms of Acanthamoeba. The mean MCC reported for propamidine is 17 to 46 µg/ml, although clinical isolates vary widely with a range of up to 500 μ g/ml.⁵⁰ The mean MCC for hexamidine has been reported as 41 μ g/ml.⁶⁰ However, clinically resistant isolates have been reported with MCC of 125 to 500 µg/ml for both propamidine and hexamidine.^{58,61} For these reasons, we do not believe diamidines should be used as monotherapy for AK. Clinically, the diamidines are well tolerated by ocular tissues, although prolonged treatment with propamidine may lead to toxic keratopathy.³⁹ Hexamidine has shown a faster amoebicidal effect than propamidine against both trophozoites and cysts in vitro.65

Toxicity of Biguanides and Diamidines. Cataract, iris atrophy, and peripheral ulcerative keratitis are all complications of AK that have been attributed to the use of topical biguanides and/or diamidines, but inflammatory complica-

tions of the disease are most likely to be involved (see section on "The Extracorneal Complications of Acanthamoeba Keratitis").

• MEDICAL TREATMENT PROTOCOLS: Anti-amoebic Therapy. The goals of medical therapy in AK include the eradication of viable cysts and trophozoites and rapid resolution of the associated inflammatory response. We use cysticidal drugs for treating AK because the encysted form is more resistant than the trophozoite to treatment, and failure to eradicate all viable cysts results in recurrence of the disease on reducing treatment intensity.

The treatment protocol used at Moorfields Eye Hospital, London, is empirical but based on both the clinical and laboratory data discussed previously and is outlined. Therapy is usually started with a biguanide (PHMB 0.02% or chlorhexidine 0.02%) and a diamidine (propamidine 0.1% or hexamidine 0.1%), although there is no clinical evidence to suggest that this is more effective than monotherapy with PHMB alone. PHMB 0.02% and hexamidine drops are administered every hour, day, and night, for 48 hours initially, followed by hourly drops by day only for a further 72 hours. Intensive early treatment is given because organisms may be more susceptible before cysts have fully matured. Epithelial toxicity is common if the dosage is maintained at this intensity. For this reason the frequency of therapy is reduced after 5 days to 2-hourly by day for 3 to 4 weeks, and then tailored to the individual case. These anti-amoebics are tapered with the goal of maintaining topical therapy 4 times daily for several weeks. In a United Kingdom multicenter study of 218 patients, the average duration of medical therapy was 6 months (range, 0.5 to 29 months).¹⁷ If drug toxicity is suspected then the anti-amoebics can be stopped for 3 to 7 days to assess the response, and if toxicity is confirmed by an improvement in clinical signs and comfort, they may be discontinued for longer before switching to or restarting a low-toxicity agent, usually PHMB, without addition of the more clinically toxic diamidines.

Although the current anti-amoebics show low or very low minimal cysticidal concentrations, the clinicopathologic correlation between the in vitro sensitivities and the clinical outcome has been less than satisfactory,^{50,61} resulting in treatment failure despite in vitro sensitivity to the anti-amoebic agent and the use of topical preparations at 66 times the minimal cysticidal concentration for PHMB and 16 times for chlorhexidine. Although the reasons for this are not well understood, it is possible that therapeutic intrastromal concentrations are not being achieved, that drugs might bind to tissue components or that they might be inactivated in vivo, or that organisms in vivo are intrinsically more resistant than in vitro. Strategies for managing this situation are outlined in the section on "Managing Persistently Culture-Positive Keratitis". The possibility of bacterial superinfection, and possibly concurrent herpes simplex infection, should also be considered in cases that do not respond to the antiamoebic regimen outlined.³⁹

Topical Corticosteroids. The role of steroids is controversial, but we believe that topical corticosteroids can have an important and beneficial role in the management of some cases of AK. Steroid treatment is unnecessary in most cases diagnosed early, which usually respond rapidly to antiamoebic drugs. However, persisting inflammation (anterior scleritis, severe pain, indolent ulcers, corneal inflammation, and anterior chamber inflammation) may respond dramatically to the addition of even low-potency topical steroid therapy, eg, prednisolone 0.5%, 4 times daily. This is not commenced at our center until a minimum of 2 weeks of biguanide treatment has been completed, when most organisms should have been killed. Severe inflammation may require higher doses of steroids at any time during the course of the disease and dexamethasone 0.1% (or equivalent) at varying frequency may be needed to control corneal and extracorneal inflammation. Steroid therapy is compatible with a medical cure, providing anti-amoebic therapy is maintained throughout and continued after the steroids have been withdrawn.^{3,66,67} This is necessary to control the recrudescence of active infection from viable cysts and we have seen recurrences in patients treated with steroids alone. We do not discontinue topical steroids until there is good control of inflammatory activity but we continue anti-amoebic therapy with a biguanide, 4 times daily for 4 weeks after steroids have been withdrawn. When the eye has been free of inflammation for 4 weeks, while using a biguanide alone, we regard the condition as cured and have successfully discontinued all therapy.

Treatment for Limbitis and Scleritis. The presence of limbitis is common in both early and late disease.³⁹ The presence and importance of this clinical sign is often overlooked and it may account for significant pain. In most cases, it can usually be successfully managed with oral nonsteroidal anti-inflammatory treatment, such as flurbiprofen 50 to 100 mg, 2 or 3 times a day. Scleritis is less common, occurring in approximately 10% of our cases,³⁴ but it can be severe and result in scleral necrosis and uncontrollable pain (see section on "Extracorneal Complication of Acanthamoeba Keratitis"). If it does not respond to flurbiprofen, then high-dose systemic steroid therapy (prednisolone 1 mg/kg/day), with systemic cyclosporine (3 to 7.5 mg/kg/day), can be used for successful control.³⁴ Systemic immunosuppression is used for an average of 7 months.³⁴ Systemic anti-amoebic therapy with oral itraconazole 100 mg daily⁵¹ is probably a useful adjunct in these cases to prevent the potential spread of trophozoites into adjacent tissues, although this complication has not been documented. Without this anti-inflammatory treatment, these eyes may need retrobulbar alcohol or enucleation for symptomatic relief, and in our experience severe inflammatory complications are the most common reason for a poor outcome. This approach to managing the inflammatory complications of AK might also be useful in the management of severe ischemic posterior segment inflammation³⁵ if its onset can be recognized early enough.

It is important to appreciate that persistent scleritis and limbitis may not be associated with the presence of viable Acanthamoeba in the cornea, and that clinical signs are unhelpful in making the distinction. Repetition of corneal cultures or biopsy may be helpful, but false negatives are common. In our experience, immunosuppression has had a beneficial effect on outcome even when viable organisms have been shown to be present in the cornea,³⁴ providing that topical biguanides have been used at the same time. No systemic dissemination of Acanthamoeba has been observed in any patient receiving systemic immunosuppression to date. The use of intensive topical anti-amoebic therapy, with or without topical steroids, may be inadequate to control scleritis. Until the introduction of oral immunosuppressive therapy, the pain of uncontrolled scleritis was a leading cause for enucleation in affected eyes at our center.34

Treatment for Persistent Epithelial Defect. This is a common problem in severe AK. Treatment involves excluding bacterial superinfection and persistent Acanthamoeba infection, as far as possible, with repeat cultures. Reducing the toxicity of treatment by discontinuing all topical therapy, except for prophylactic use of a low-frequency nonpreserved broad-spectrum antibiotic to prevent bacterial superinfection, for several days may result in a rapid improvement in clinical signs, after which anti-amoebic therapy can be reintroduced if necessary. In very inflamed eves treatment of inflammation, as described previously, will often encourage epithelialization. If these measures have failed then a lamellar keratectomy of necrotic tissue, within the ulcer, is both therapeutic and diagnostic when the specimen is divided for culture and histology. An amniotic membrane may also, but not invariably, help re-epithelialization when combined with a keratectomy.²

• SURGICAL MANAGEMENT: Epithelial Debridement. Extensive debridement of the affected area of corneal epithelium may in itself be therapeutic if it is performed early when the disease is intraepithelial. This is usually done in our center as part of the initial investigation of the disease when the epithelium is removed for cultures and histology as well as to promote penetration of topical therapy. Repeated debridement is used in some centers to improve drug penetration.⁴⁰

Cryotherapy. In vitro studies of AK have shown that cryotherapy kills trophozoites but not cysts, unless combined with medical treatment.^{68,69} We have used cryotherapy rarely for persistently culture-positive AK unresponsive to the less destructive measures described in the upcoming section on this problem. It is critical that persistent infection

be distinguished from persistent inflammation before using this treatment, because endothelial failure is a side effect. The technique uses a double freeze-thaw using a retinal cryoprobe, with maintenance of each freeze until an ice ball has formed in the stroma around the applicator. Numerous contiguous applications are needed to treat the whole cornea.

Corneal Graft Surgery. Therapeutic keratoplasty for management of the acute complications of AK has, with few exceptions in small numbers of patients,^{3,70} generally been reported to have poor results.^{71–73} Since the introduction of the biguanides as medical therapy, PK has not been recommended as a treatment for the elimination of organisms;¹⁻³ therapeutic keratoplasty was not required in a consecutive series of 111 patients in our center treated with PHMB and propamidine.⁴⁹ Therapeutic keratoplasty should therefore be reserved as a treatment for: 1) corneal perforation that does not respond to corneal gluing, 2) intumescent cataract, or 3) fulminant corneal abscess. Many of these eyes will be severely inflamed with uncontrolled scleritis and limbitis, which we treat before surgery with systemic immunosuppression using prednisolone (0.5 to 1 mg/kg/day) and cyclosporine (3 to 7.5 mg/kg/day), which is tapered as inflammation is controlled in the postgraft period. The extent of the infected corneal tissue cannot be identified and should be assumed to include the entire cornea so that, unlike grafts for other corneal infections, which should be large enough to remove all contaminated tissue, the graft for AK should be kept to the minimum size required to excise all ulcerated and necrotic tissue, retaining clinically healthy (but usually subclinically infected) tissue. This is because of the risk of rejection with large grafts and because repeat grafting may be needed as a result of recurrence; a further graft represents a new food source for the organism and can be used to attract residual amoebae.⁷¹ Recurrence of disease in a graft was frequent in the first 2 weeks after surgery when keratoplasty was performed in an inflamed eye before the introduction of biguanides;⁵⁹ it typically involved the donor periphery, usually without clinical involvement of the host.⁷¹ Late recurrences, several months after surgery, may also occur. Anti-amoebic therapy should be used before surgery and be continued postoperatively using drugs and doses that will minimize or avoid signs of toxicity. PHMB 0.02% has low clinical toxicity in most patients and is clinically less than that with either of the diamidines. We use PHMB 0.02%, 6 to 8 times daily immediately after surgery, with an adequate level of topical steroid to control inflammation. This should be continued for at least 3 weeks while results of culture of the host keratectomy specimen are awaited. If viable organisms are cultured it is prudent to continue anti-amoebic therapy 4 times daily while high-doses of steroids are needed, usually 6 months after surgery, as recurrent AK has occurred up to 3 months after an initially successful transplant. If culture of the excised host cornea is negative after 3 weeks we assume that most viable amoebae have been treated, and the topical anti-amoebic therapy is reduced to 4 times daily and stopped after 1 month.

In our center therapeutic keratoplasty is rarely used but lamellar or PK to improve vision is carried out in patients with scarred corneas and/or irregular astigmatism. The outcome of corneal transplantation is good in this group of patients.^{3,74,71} Exacerbations of scleritis and limbitis may occur following graft surgery in these eyes and may need to be treated with systemic anti-inflammatory treatment.

• MANAGING PERSISTENTLY CULTURE-POSITIVE KERA-

TITIS: In our center 11 of 180 culture-positive cases of AK developed disease that was attributable to persistence of viable organisms in the cornea (shown by one or more positive cultures) following therapy with a biguanide, usually combined with a diamidine. Of these cases, 1 of 11 was enucleated (for pain relief) and 3 of 11 required therapeutic keratoplasty. In vitro sensitivity testing showed that all these cases were attributable to organisms resistant to diamidines but fully sensitive to biguanides. All cases, with one exception, were misdiagnosed for 6 or more weeks and in 40% exacerbations of disease followed a reduction in topical steroid therapy. It is important to try to differentiate persistently culture-positive cases from those with persistent inflammation, which may be caused by the severe inflammatory response in the cornea or in extracorneal tissues, and is unrelated to infection.⁶¹ Neither confocal microscopy nor PCR can be expected to distinguish between viable and nonviable Acanthamoeba cysts; this leaves culture of corneal scrapes or biopsies as the only certain way of identifying persistent culturepositive disease. Unfortunately, a negative culture result does not confirm that all the viable organisms have been treated unless a substantial corneal excision biopsy has been taken.

Our recommendations for treatment of these cases of persistently culture-positive AK are: first, exclude bacterial, fungal, or herpes superinfection; then, providing the patient is on a biguanide, control the inflammation adequately with topical steroids and systemic immunosuppression as described previously. Next, we review the anti-amoebic therapy given and document the duration and combinations of therapy already used to identify which alternative therapies have been untried. We then combine a biguanide with a diamidine to gain the potentially enhanced effect of dual therapy, if this has not been done. We next switch between PHMB 0.02% and chlorhexidine 0.02% as well as switching between the diamidines (propamidine and hexamidine). Once these combinations have been used we increase the concentration of PHMB to 0.06% or chlorhexidine to 0.2% for a trial period. We have not yet used other agents topically or systemically as the in vitro data do not suggest any that are likely to be effective against Acanthamoeba cysts. If these measures fail then cryotherapy, as described previously, and therapeutic keratoplasty are the last options available for treatment. Repeated corneal cultures must be carried out to identify the continuing persistence of viable *Acanthamoeba* and possible development of resistance.

PROGNOSIS

THE MOST IMPORTANT FACTORS AFFECTING PROGNOSIS are severity of disease at presentation³⁸ and the interval between the onset of symptoms and the start of effective therapy; more than 3 weeks is associated with a worse prognosis.^{36,37} Very few patients do badly who are diagnosed within this period. The best data on current outcomes, in a large number of patients, come from the two United Kingdom national surveys reporting on 349 cases. One limitation of these studies is that the disease process is so prolonged that 86 patients were still under review or lost to follow-up at the end of the studies. However, 40 of 349 (11%) had a keratoplasty, 2 were enucleated, 21 of 349 (6%) had cataract surgery. The mean duration of therapy was between 4 and 5 months with a range of 0.5 to 50 months. In the 229 eyes of patients who had completed treatment episodes, the visual acuity outcomes were 6/6 or better in 150 (65.5%), 6/9 to 6/12 in 70 (30.5%), 6/18 to 6/60 in 5 (2.0%), perception of light in 2 (2.0%), and enucleated in 2 (2.0%). These data give an overview of current therapeutic outcomes in the United Kingdom.

WHERE ARE WE NOW?

A PRINCIPAL CHALLENGE FOR PATIENTS WITH AK, AND their physicians, is to obtain a diagnosis and appropriate therapy with biguanides, probably combined with diamidines, within 3 weeks of the onset of symptoms; the prognosis is excellent for patients treated within this period. Early recognition of disease is less frequent in non–CLs users; this can be remedied by prompt specialist investigation of patients with keratitis that is persistent after an appropriate treatment trial for more common causes of infection.

In CL users the epidemiologic studies suggest that the disease is largely preventable by adherence to good hygiene practice, or the use of disposable lenses, in addition to avoiding contamination of the CLs and storage cases with domestic tap or swimming pool water. Although much is understood about the pathogenesis of corneal invasion, we have no understanding of the causes of the severe noninfectious extracorneal inflammatory disorders of scleritis and ischemic posterior segment inflammation that lead to blindness in a few patients with severe disease. Further study into the causes and treatment of these conditions is needed.

Diagnosis is based on clinical signs, which may be complicated by the effect of co-infection with other organisms, compounded by the poor sensitivity of culture or histology that may be negative in 40% to 50% of cases at the first attempt. Confocal microscopy has been recommended as an alternative to culture, but we believe the sensitivity and specificity of this technique is too low to rely on it for a definitive diagnosis. Detection of *Acanthamoeba* DNA by PCR has a sensitivity of 80% or more and is very specific but is not routinely available; a commercial kit for this would be a major step forward in the management of the disease. Currently, unless culture, histology, or PCR are positive, cases that are deteriorating should be treated as though the diagnosis is provisional. Culture and sampling techniques are within the remit of any microbiology laboratory.

Therapy is dependent on the elimination of viable cysts. The only available and consistently cysticidal agents are the two biguanides, chorhexidine and PHMB, which can be used in various concentrations. The diamidines (propamidine and hexamidine) have also been widely used, but some organisms are fully resistant to these in vitro and this has been associated with poor clinical outcomes. There is concern about the potential toxicity of the biguanides, neither of which is licensed for use in keratitis; another major step forward will be the licensing of one of these as an orphan medication, such that associated data on toxicity, antimicrobial efficacy, and pharmacokinetics would result. The use of both topical steroids and systemic anti-inflammatory therapy remains controversial, but we believe that both are essential in the treatment of the few cases with severe corneal and extracorneal inflammatory complications of the disease and that they are safe to use, providing biguanide therapy is used concurrently.

The role of keratoplasty is now largely restricted to the visual rehabilitation of eyes in which a medical cure has been achieved. Despite the in vitro efficacy of the biguanides, there is in vivo resistance in about 5% of cases, for uncertain reasons, and the measures for managing this situation are complex. Clearly, there is a need for more effective drugs in the treatment of AK.

Acanthamoeba keratitis, like herpes keratitis (with which it is often confused), remains a challenging disease to treat because of the resistance of the pathogen to conventional antimicrobial therapy and the ill-understood role of the host inflammatory response that so often complicates the therapy of severe disease.

THIS STUDY WAS SUPPORTED BY THE DEPARTMENT OF HEALTH THROUGH AN AWARD MADE BY THE NATIONAL INSTITUTE of Health Research, London, United Kingdom to Moorfields Eye Hospital and the UCL Institute of Ophthalmology for the Specialist Biomedical Research Centre in Ophthalmology, the Special Trustees of Moorfields Eye Hospital (Dr Dart), and by an Action Medical Research Fellowship (Dr Saw). The authors indicate no financial conflict of interest. Involved in design and conduct of study (J.D., S.K., V.S.); collection of data (J.D., S.K., V.S.); management, analysis, and interpretation of data (J.D., S.K., V.S.); and preparation (J.D., S.K., V.S.), review, and approval of the manuscript (S.K., V.S.). The Moorfields Eye Hospital Research Governance Committee does not require ethics approval of this study.

REFERENCES

- 1. Awwad ST, Petroll WM, McCulley JP, Cavanagh HD. Updates in Acanthamoeba keratitis. Eye Contact Lens 2007; 33:1–8.
- 2. Hammersmith KM. Diagnosis and management of Acanthamoeba keratitis. Curr Opin Ophthalmol 2006;17:327–331.
- Illingworth CD, Cook SD. Acanthamoeba keratitis. Surv Ophthalmol 1998;42:493–508.
- 4. Alizadeh H, Apte S, El Agha MS, et al. Tear IgA and serum IgG antibodies against Acanthamoeba in patients with Acanthamoeba keratitis. Cornea 2001;20:622–627.
- Ibrahim YW, Boase DL, Cree IA. Factors affecting the epidemiology of Acanthamoeba keratitis. Ophthalmic Epidemiol 2007;14:53–60.
- Watson S, Dart JKG. Acanthamoeba keratitis. In: Johnson GJ, Minassian D, Weale RA, West SK, editors. The Epidemiology of Eye Disease. London, England: Arnold, 2003: 200–205.
- Srinivasan M, Gonzales CA, George C, et al. Epidemiology and aetiological diagnosis of corneal ulceration in Madurai, South India. Br J Ophthalmol 1997;81:965–971.
- Bharathi MJ, Ramakrishnan R, Meenakshi R, Padmavathy S, Shivakumar C, Srinivasan M. Microbial keratitis in South India: influence of risk factors, climate, and geographical variation. Ophthalmic Epidemiol 2007;14:61–69.

- Houang E, Lam D, Fan D, Seal D. Microbial keratitis in Hong Kong: relationship to climate, environment and contact-lens disinfection. Trans R Soc Trop Med Hyg 2001;95: 361–367.
- Butler TK, Males JJ, Robinson LP, et al. Six-year review of Acanthamoeba keratitis in New South Wales, Australia: 1997–2002. Clin Experiment Ophthalmol 2005;33:41–46.
- 11. Acharya NR, Lietman TM, Margolis TP. Parasites on the rise: a new epidemic of Acanthamoeba keratitis. Am J Ophthalmol 2007;144:292–293.
- Stehr-Green JK, Bailey TM, Visvesvara GS. The epidemiology of Acanthamoeba keratitis in the United States. Am J Ophthalmol 1989;107:331–336.
- 13. Radford CF, Minassian DC, Dart JK. Acanthamoeba keratitis in England and Wales: incidence, outcome, and risk factors. Br J Ophthalmol 2002;86:536–542.
- 14. Sharma S, Garg P, Rao GN. Patient characteristics, diagnosis, and treatment of non-contact lens related Acanthamoeba keratitis. Br J Ophthalmol 2000;84:1103–1108.
- 15. Kilvington S, Gray T, Dart J, et al. Acanthamoeba keratitis: the role of domestic tap water contamination in the United Kingdom. Invest Ophthalmol Vis Sci 2004;45:165–169.
- Mathers WD, Sutphin JE, Lane JA, Folberg R. Correlation between surface water contamination with amoeba and the onset of symptoms and diagnosis of amoeba-like keratitis. Br J Ophthalmol 1998;82:1143–1146.

- Radford CF, Lehmann OJ, Dart JK. Acanthamoeba keratitis: multicentre survey in England 1992–1996. National Acanthamoeba Keratitis Study Group. Br J Ophthalmol 1998; 82:1387–1392.
- Watt KG, Swarbrick HA. Trends in microbial keratitis associated with orthokeratology. Eye Contact Lens 2007;33: 373–377.
- Joslin CE, Tu EY, Shoff ME, et al. The association of contact lens solution use and Acanthamoeba keratitis. Am J Ophthalmol 2007;144:169–180.
- Joslin CE, Tu EY, McMahon TT, Passaro DJ, Stayner LT, Sugar J. Epidemiological characteristics of a Chicago-area Acanthamoeba keratitis outbreak. Am J Ophthalmol 2006; 142:212–217.
- Jeong HJ, Lee SJ, Kim JH, et al. Acanthamoeba: keratopathogenicity of isolates from domestic tap water in Korea. Exp Parasitol 2007;117:357–367.
- Dart JK, Radford CF, Minassian D, Verma S, Stapleton F. Risk factors for microbial keratitis with contemporary contact lenses: a case-control study. Ophthalmology 2008;115: 1647–1654.
- 23. Stapleton F, Keay L, Edwards K, et al. The incidence of contact lens-related microbial keratitis in Australia. Oph-thalmology 2008;115:1655–1662.
- 24. Clarke DW, Niederkorn JY. The pathophysiology of Acanthamoeba keratitis. Trends Parasitol 2006;22:175–180.
- 25. Clarke DW, Niederkorn JY. The immunobiology of Acanthamoeba keratitis. Microbes Infect 2006;8:1400–1405.
- 26. Clarke DW, Alizadeh H, Niederkorn JY. Failure of Acanthamoeba castellanii to produce intraocular infections. Invest Ophthalmol Vis Sci 2005;46:2472–2478.
- Van Klink F, Taylor WM, Alizadeh H, Jager MJ, van Rooijen N, Niederkorn JY. The role of macrophages in Acanthamoeba keratitis. Invest Ophthalmol Vis Sci 1996;37: 1271–1281.
- Hurt M, Apte S, Leher H, Howard K, Niederkorn J, Alizadeh H. Exacerbation of Acanthamoeba keratitis in animals treated with anti-macrophage inflammatory protein 2 or antineutrophil antibodies. Infect Immun 2001;69:2988– 2995.
- 29. McClellan K, Howard K, Niederkorn JY, Alizadeh H. Effect of steroids on Acanthamoeba cysts and trophozoites. Invest Ophthalmol Vis Sci 2001;42:2885–2893.
- Van Klink F, Leher H, Jager MJ, Alizadeh H, Taylor W, Niederkorn JY. Systemic immune response to Acanthamoeba keratitis in the Chinese hamster. Ocul Immunol Inflamm 1997;5:235–244.
- Van Klink F, Alizadeh H, He Y, et al. The role of contact lenses, trauma, and Langerhans cells in a Chinese hamster model of Acanthamoeba keratitis. Invest Ophthalmol Vis Sci 1993;34:1937–1944.
- Yang YF, Matheson M, Dart JK, Cree IA. Persistence of Acanthamoeba antigen following Acanthamoeba keratitis. Br J Ophthalmol 2001;85:277–280.
- McClellan K, Howard K, Mayhew E, Niederkorn J, Alizadeh H. Adaptive immune responses to Acanthamoeba cysts. Exp Eye Res 2002;75:285–293.
- Lee GA, Gray TB, Dart JK, et al. Acanthamoeba sclerokeratitis: treatment with systemic immunosuppression. Ophthalmology 2002;109:1178–1182.

- 35. Awwad ST, Heilman M, Hogan RN, et al. Severe reactive ischemic posterior segment inflammation in Acanthamoeba keratitis: a new potentially blinding syndrome. Ophthalmology 2007;114:313–320.
- Claerhout I, Goegebuer A, van Den BC, Kestelyn P. Delay in diagnosis and outcome of Acanthamoeba keratitis. Graefes Arch Clin Exp Ophthalmol 2004;242:648–653.
- Bacon AS, Dart JK, Ficker LA, Matheson MM, Wright P. Acanthamoeba keratitis. The value of early diagnosis. Ophthalmology 1993;100:1238–1243.
- Tu EY, Joslin CE, Sugar J, Shoff ME, Booton GC. Prognostic factors affecting visual outcome in Acanthamoeba keratitis. Ophthalmology 2008;115:1998–2003.
- Bacon AS, Frazer DG, Dart JK, Matheson M, Ficker LA, Wright P. A review of 72 consecutive cases of Acanthamoeba keratitis, 1984–1992. Eye 1993;7:719–725.
- Sun X, Zhang Y, Li R, et al. Acanthamoeba keratitis: clinical characteristics and management. Ophthalmology 2006;113: 412–416.
- Mathers WD, Goldberg MA, Sutphin JE, Ditkoff JW, Folberg R. Coexistent Acanthamoeba keratitis and herpetic keratitis. Arch Ophthalmol 1997;115:714–718.
- Murthy S, Hawksworth NR, Cree I. Progressive ulcerative keratitis related to the use of topical chlorhexidine gluconate (0.02%). Cornea 2002;21:237–239.
- Herz NL, Matoba AY, Wilhelmus KR. Rapidly progressive cataract and iris atrophy during treatment of Acanthamoeba keratitis. Ophthalmology 2008;115:866–869.
- 44. Mathers WD. Acanthamoeba: a difficult pathogen to evaluate and treat. Cornea 2004;23:325.
- 45. Parmar DN, Awwad ST, Petroll WM, Bowman RW, McCulley JP, Cavanagh HD. Tandem scanning confocal corneal microscopy in the diagnosis of suspected Acanthamoeba keratitis. Ophthalmology 2006;113:538–547.
- 46. Tu EY, Joslin CE, Sugar J, Booton GC, Shoff ME, Fuerst PA. The relative value of confocal microscopy and superficial corneal scrapings in the diagnosis of Acanthamoeba keratitis. Cornea 2008;27:764–772.
- Lehmann OJ, Green SM, Morlet N, et al. Polymerase chain reaction analysis of corneal epithelial and tear samples in the diagnosis of Acanthamoeba keratitis. Invest Ophthalmol Vis Sci 1998;39:1261–1265.
- 48. Mathers WD, Nelson SE, Lane JL, Wilson ME, Allen RC, Folberg R. Confirmation of confocal microscopy diagnosis of Acanthamoeba keratitis using polymerase chain reaction analysis. Arch Ophthalmol 2000;118:178–183.
- 49. Duguid IG, Dart JK, Morlet N, et al. Outcome of Acanthamoeba keratitis treated with polyhexamethyl biguanide and propamidine. Ophthalmology 1997;104:1587–1592.
- Elder MJ, Kilvington S, Dart JK. A clinicopathologic study of in vitro sensitivity testing and Acanthamoeba keratitis. Invest Ophthalmol Vis Sci 1994;35:1059–1064.
- Schuster FL, Visvesvara GS. Opportunistic amoebae: challenges in prophylaxis and treatment. Drug Resist Updat 2004;7:41–51.
- 52. Bouyer S, Imbert C, Daniault G, Cateau E, Rodier MH. Effect of caspofungin on trophozoites and cysts of three species of Acanthamoeba. J Antimicrob Chemother 2007; 59:122–124.
- 53. Schuster FL, Guglielmo BJ, Visvesvara GS. In-vitro activity of miltefosine and voriconazole on clinical isolates of free-living

amoebas: Balamuthia mandrillaris, *Acanthamoeba* spp., and Naegleria fowleri. J Eukaryot Microbiol 2006;53:121–126.

- Nacapunchai D, Phadungkul K, Kaewcharus S. In vitro effect of artesunate against *Acanthamoeba* spp. Southeast Asian J Trop Med Public Health 2002;33:S49–S52.
- Mathers W. Use of higher medication concentrations in the treatment of Acanthamoeba keratitis. Arch Ophthalmol 2006;124:923.
- Rahman MR, Minassian DC, Srinivasan M, Martin MJ, Johnson GJ. Trial of chlorhexidine gluconate for fungal corneal ulcers. Ophthalmic Epidemiol 1997;4:141–149.
- Seal DV. Acanthamoeba keratitis update-incidence, molecular epidemiology and new drugs for treatment. Eye 2003;17: 893–905.
- Kilvington S, Hughes R, Byas J, Dart J. Activities of therapeutic agents and myristamidopropyl dimethylamine against Acanthamoeba isolates. Antimicrob Agents Chemother 2002;46:2007–2009.
- 59. Larkin DF, Kilvington S, Dart JK. Treatment of Acanthamoeba keratitis with polyhexamethylene biguanide. Ophthalmology 1992;99:185–191.
- Hay J, Kirkness CM, Seal DV, Wright P. Drug resistance and Acanthamoeba keratitis: the quest for alternative antiprotozoal chemotherapy. Eye 1994;8:555–563.
- Perez-Santonja JJ, Kilvington S, Hughes R, Tufail A, Matheson M, Dart JK. Persistently culture positive Acanthamoeba keratitis: in vivo resistance and in vitro sensitivity. Ophthalmology 2003;110:1593–1600.
- 62. Larkin DF, Berry M, Easty DL. In vitro corneal pathogenicity of Acanthamoeba. Eye 1991;5:560–568.
- 63. Lim N, Goh D, Bunce C, et al. Comparison of polyhexamethylene biguanide and chlorhexidine as monotherapy agents in the treatment of Acanthamoeba keratitis. Am J Ophthalmol 2008;145:130–135.
- 64. Kosrirukvongs P, Wanachiwanawin D, Visvesvara GS. Treatment of Acanthamoeba keratitis with chlorhexidine. Ophthalmology 1999;106:798–802.
- 65. Perrine D, Chenu JP, Georges P, Lancelot JC, Saturnino C, Robba M. Amoebicidal efficiencies of various diamidines against two strains of Acanthamoeba polyphaga. Antimicrob Agents Chemother 1995;39:339–342.
- Radford CF, Bacon AS, Dart JK, Minassian DC. Risk factors for Acanthamoeba keratitis in contact lens users: a casecontrol study. BMJ 1995;310:1567–1570.

- Park DH, Palay DA, Daya SM, Stulting RD, Krachmer JH, Holland EJ. The role of topical corticosteroids in the management of Acanthamoeba keratitis. Cornea 1997;16:277– 283.
- Matoba AY, Pare PD, Le TD, Osato MS. The effects of freezing and antibiotics on the viability of Acanthamoeba cysts. Arch Ophthalmol 1989;107:439–440.
- 69. Binder PS. Cryotherapy for medically unresponsive Acanthamoeba keratitis. Cornea 1989;8:106–114.
- Chen WL, Wu CY, Hu FR, Wang IJ. Therapeutic penetrating keratoplasty for microbial keratitis in Taiwan from 1987 to 2001. Am J Ophthalmol 2004;137:736–743.
- Ficker LA, Kirkness C, Wright P. Prognosis for keratoplasty in Acanthamoeba keratitis. Ophthalmology 1993;100:105– 110.
- Kashiwabuchi RT, de Freitas D, Alvarenga LS, et al. Corneal graft survival after therapeutic keratoplasty for Acanthamoeba keratitis. Acta Ophthalmol 2008;86:666–669.
- Sony P, Sharma N, Vajpayee RB, Ray M. Therapeutic keratoplasty for infectious keratitis: a review of the literature. CLAO J 2002;28:111–118.
- Awwad ST, Parmar DN, Heilman M, Bowman RW, McCulley JP, Cavanagh HD. Results of penetrating keratoplasty for visual rehabilitation after Acanthamoeba keratitis. Am J Ophthalmol 2005;140:1080–1084.
- 75. Ishibashi Y, Matsumoto Y, Kabata T, et al. Oral itraconazole and topical miconazole with debridement for Acanthamoeba keratitis. Am J Ophthalmol 1990;109:121–126.
- Seal D, Hay J, Kirkness C, et al. Successful medical therapy of Acanthamoeba keratitis with topical chlorhexidine and propamidine. Eye 1996;10:413–421.
- Azuara-Blanco A, Sadiq AS, Hussain M, Lloyd JH, Dua HS. Successful medical treatment of Acanthamoeba keratitis. Int Ophthalmol 1997;21:223–227.
- Hargrave SL, McCulley JP, Husseini Z. Results of a trial of combined propamidine isethionate and neomycin therapy for Acanthamoeba keratitis. Brolene Study Group. Ophthalmology 1999;106:952–957.
- 79. Thebpatiphat N, Hammersmith KM, Rocha F, et al. Acanthamoeba keratitis: a parasite on the rise. Cornea 2007;26: 701–706.
- Allan BD, Dart JK. Strategies for the management of microbial keratitis. Br J Ophthalmol 1995;79:777–786.

LABORATORY DIAGNOSIS

• SPECIMEN COLLECTION AND HANDLING: Progression is slow in Acanthamoeba keratitis (AK) and it is likely that the probability of recovering organisms will be optimized if antimicrobial therapy is stopped 1 to 2 days before taking cultures or biopsies in patients already on treatment. Intensive treatment may be initiated after obtaining appropriate specimens for culture and staining.

Our protocol for diagnosis includes culture and histology of affected corneal epithelium and stroma. Epithelial specimens are taken with a blade and divided in half; one specimen is fixed in formaldehyde and sent for histopathologic analysis and the other is plated directly onto nonnutrient agar or placed in normal saline (0.9%) for culture in the laboratory. Epithelial specimens are also smeared onto a glass slide for microbiological stains. Corneal scrapes of the underlying stroma are taken, when Bowman membrane has been breached, and plated directly onto non-nutrient agar and glass slides for histology. Bacterial and fungal investigations are also performed routinely (glass slide smear, blood agar, brain-heart-infusion broth, Robertson's cooked meat broth, and Sabouraud agar) and a specimen taken for herpes polymerase chain reaction. A corneal biopsy is performed when the initial cultures have been negative and if there is a poor clinical response to treatment after 1 to 2 months. A corneal biopsy will often provide either histologic or microbiological confirmation if processed appropriately, because of the long time the organisms remain within the cornea.³² When there is no extensive area of ulceration, a 3-mm skin trephine is used to mark an area on the edge of the pupillary zone, including clinically involved and uninvolved tissue, and a lamellar corneal biopsy is taken with a 30-degree or crescent blade; the specimen is then divided for culture and histology.⁸⁰ If an extensive area of necrotic tissue is present, it is excised with some healthy tissue at the margin. Excision biopsy of necrotic tissue facilitates epithelialization and provides a large specimen, allowing the status of the infection to be established. Amniotic membrane grafts can be placed after removing necrotic tissue and sometimes aid epithelialization.²

• HISTOPATHOLOGY TECHNIQUES: It is rarely possible to identify *Acanthamoeba* on Gram stain. Smears may be stained with periodic acid schiff, hematoxylin-eosin, or calcafluor white. The latter requires a fluorescent microscope and is probably not superior to the alternatives. All of these stains are also useful for fungi. Immunostaining with immunoperoxidase using a polyclonal antibody for *Acanthamoeba* is our method of choice but the antibody is not commercially available.³² Epithelial specimens and corneal biopsies (Figure, Fourth row, left) are prepared for histology in the same way.

• CULTURE TECHNIQUES: Non-nutrient agar plates are directly inoculated over an area of approximately 0.5 cm imes0.5 cm. On receipt in the laboratory, the inoculated area of agar is excised from the plate and inverted onto an E. coli-seeded non-nutrient agar plate. This procedure avoids exposing the patient to the risk of *E*. coli contamination. Epithelial and stromal biopsies that have been placed in normal saline are partially homogenized and then plated directly onto E. coli-seeded non-nutrient agar. All culture plates are incubated at 37 C for 72 hours. If there is no growth at this stage, the plates are incubated at 30 C for a further 72 hours. If there has been no growth by 6 days the specimen is cultured at room temperature because some isolates grow better at lower temperatures. Cultures may occasionally take 3 weeks to grow using this protocol and specimens are not discarded in our laboratory until the end of this period. On E. coli-seeded non-nutrient agar plates, Acanthamoeba will feed on the bacteria and leave identifiable tracks. Trophozoites in these tracks can be seen with the binocular microscope, particularly when their vacuoles contract. In vitro sensitivity testing of isolates is available in specialized centers only, and may be indicated in persistent or recurrent cases with a poor clinical response to treatment.



Biosketch

Dr John K. G. Dart is a Consultant Ophthalmologist in the Corneal and External disease service at Moorfields Eye Hospital and Hon Reader in Ophthalmology at The Institute of Ophthalmology, University College London. He is Deputy Director of Research at Moorfields. Dr Dart's research interests are in ocular infections, inflammatory diseases of the anterior segment, and ocular surface diseases. He has published over 150 peer reviewed papers, 15 chapters, 1 book and another 50 additional articles in these fields.